

Regeneration of a Class 111 Trifurcation with the Inverted Periosteal Graft



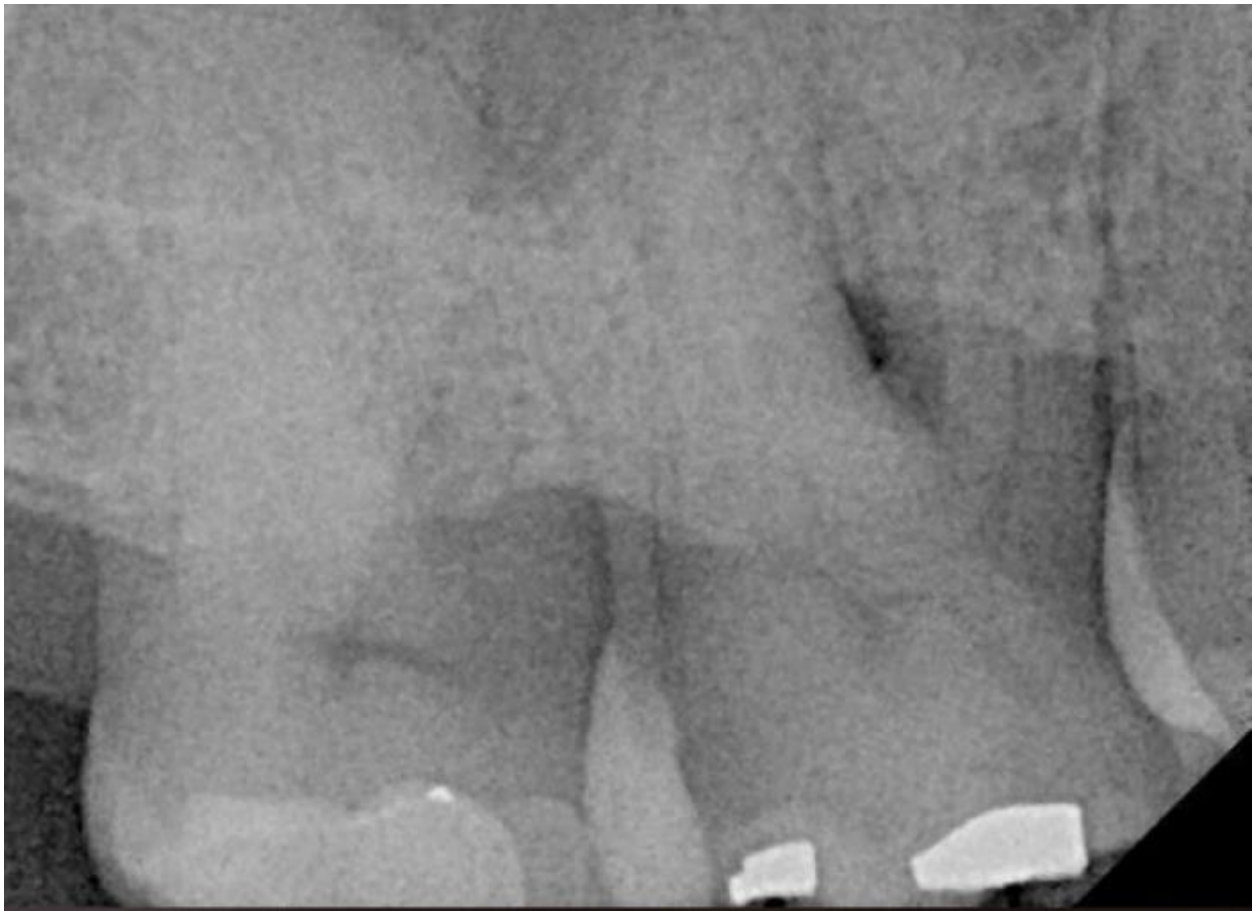

Grafting material used was [Immediate Graft™](#) mixed
with [OsseoConduct™](#) β TCP perio granules.



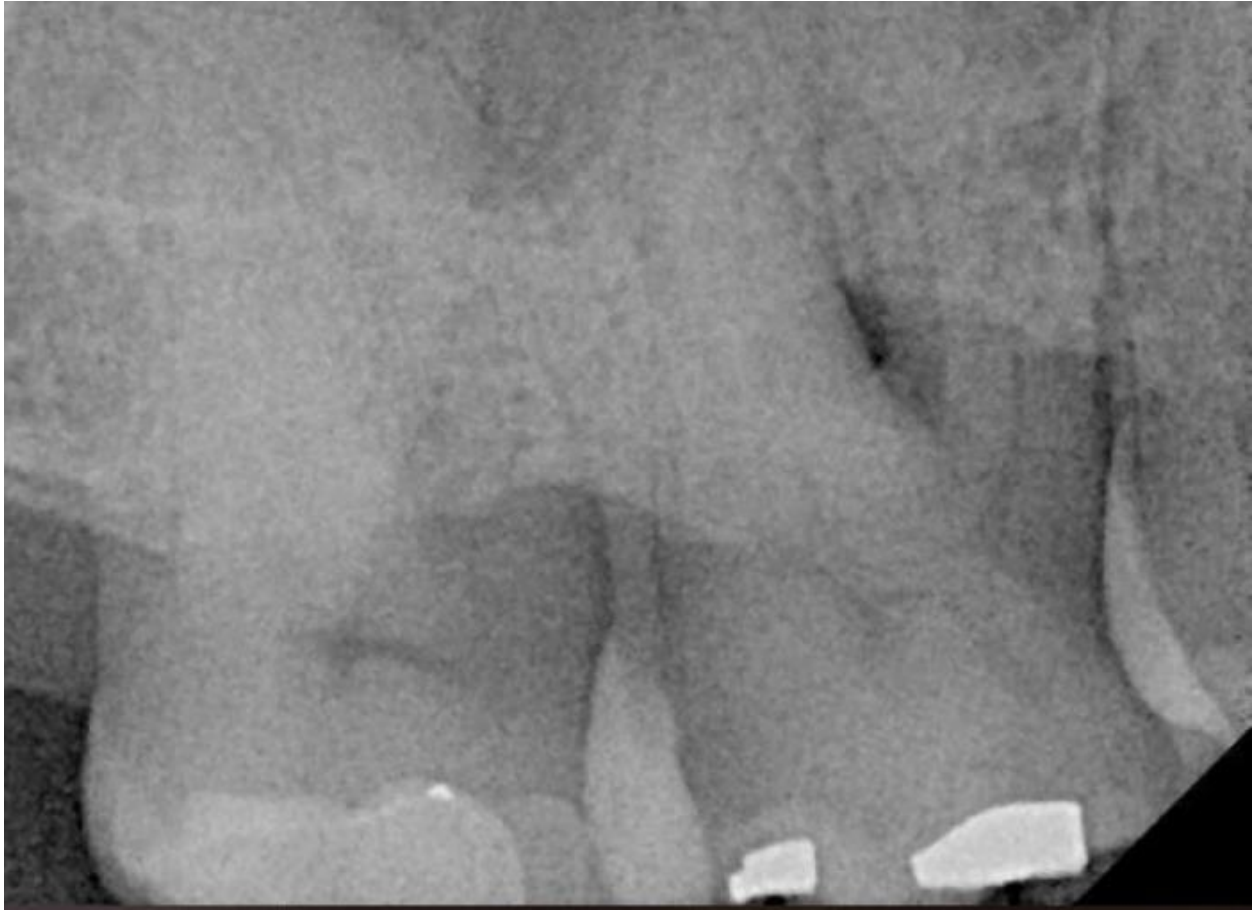

Surgical photograph of the trifurcation lesion



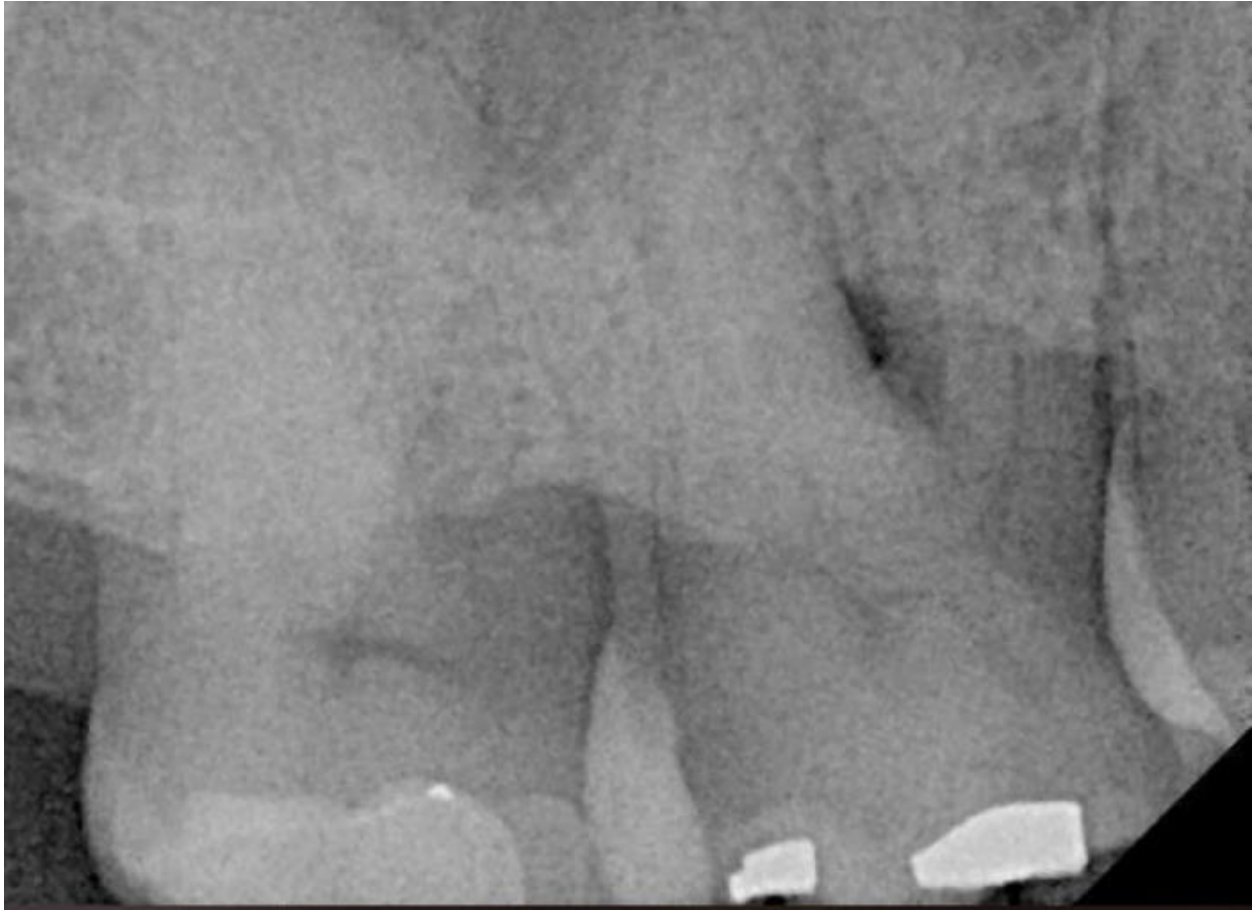

6 week post op radiograph showing regeneration of the trifurcation lesion and probing within normal limits

Grafting material used was [Immediate Graft™](#) mixed with [OsseoConduct™](#) β TCP perio granules