

Regenerating Circumferential Bone Loss





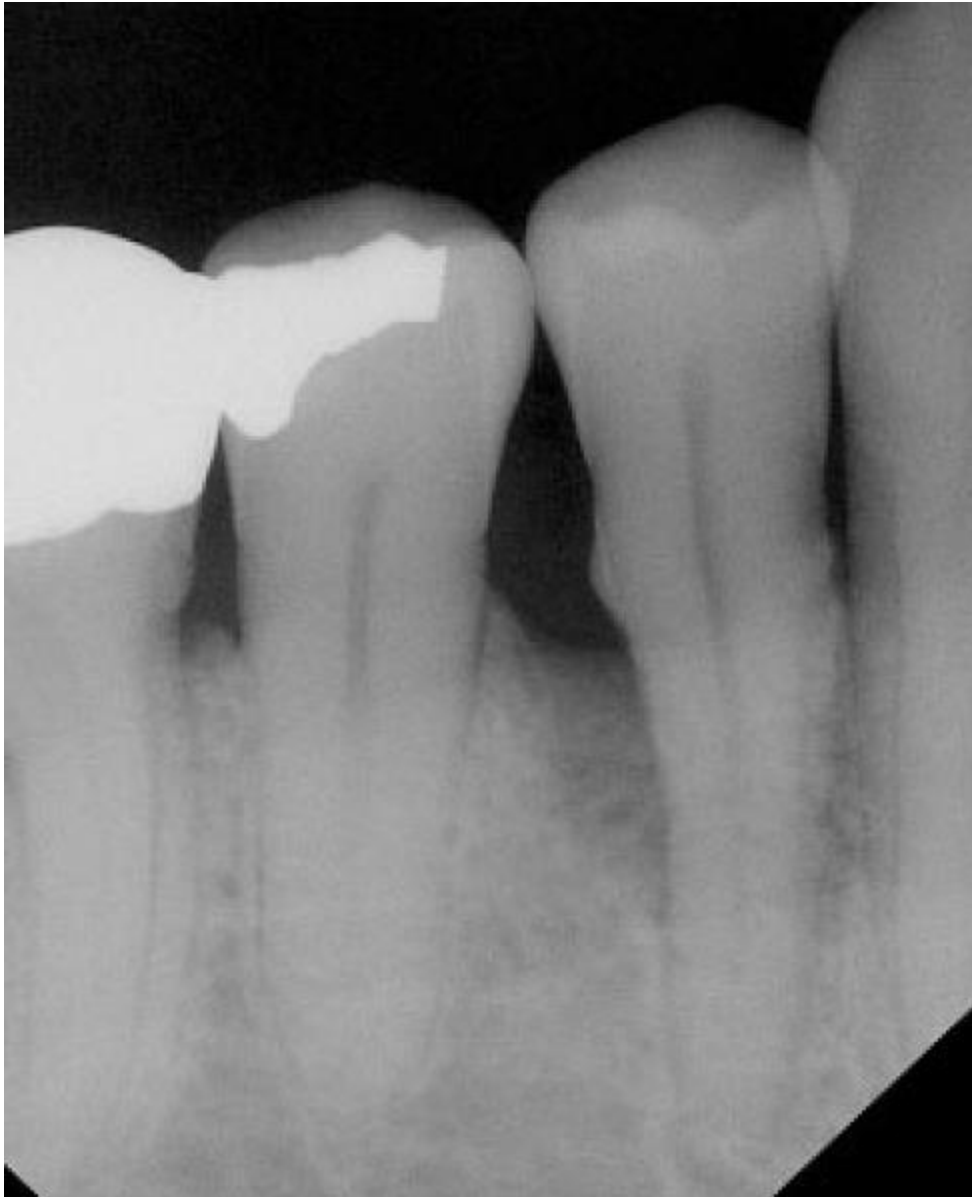

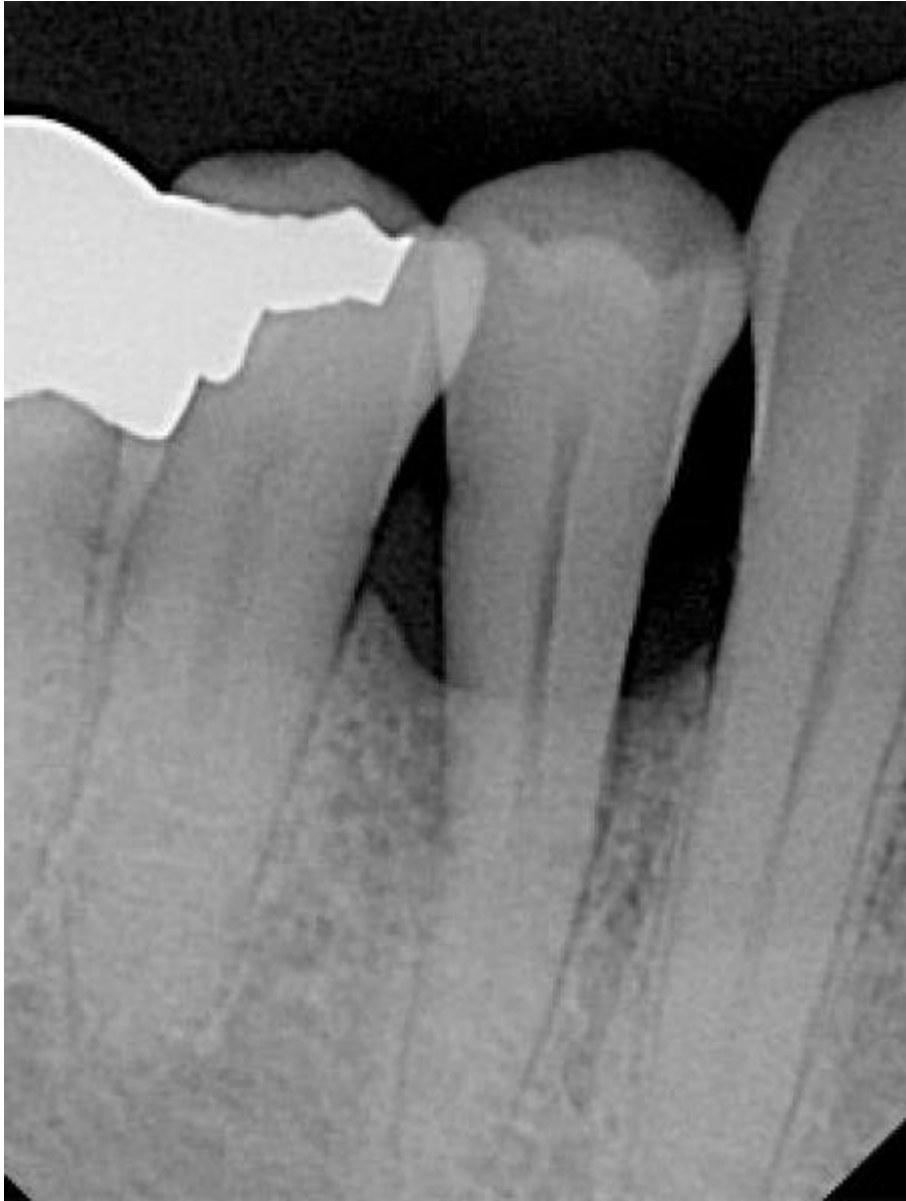

Tooth #21 presented with class three mobility and severe circumferential bone loss.

The graft material used was [Immediate Graft™](#) mixed with [OsseoConduct™](#) β TCP Perio granules. The occlusion was adjusted to remove any occlusal contacts and the surgery was the [Inverted Periosteal Graft](#). Post op probings were normal with healthy gingiva.